

### The Open Parasitology Journal

Content list available at: https://openparasitologyjournal.com



#### CASE REPORT

# Co-infection Paragonimiasis-pulmonary Tuberculosis Discovered from a Man in Abidjan, Côte d'Ivoire: Case Report

N'da Angbeletchi David AKA<sup>1,\*</sup>, Fatoumata Coulibaly<sup>2</sup>, Mocket Adolphe Ehouman<sup>3</sup> and Ettawa Alphonse Dadie<sup>4</sup>

#### Abstract:

#### Introduction:

Paragonimiasis is a very uncommon zoonosis in sub-Saharan Africa. It is a trematodial disease contracted by eating fresh or undercooked crustaceans harboring a parasite of the genus *Paragonimus*. About fifteen species of *Paragonimus* are pathogenic to humans. In Africa, three species are frequently encountered: *Paragonimus africanus*, *Paragonimus uterobilatéralis*, and *Paragonimus westermani*. Clinically, it has similarities with pulmonary tuberculosis so that confusion is quickly made.

#### Case Report:

We report here a case of paragonimiasis discovered incidentally in a security guard man, 26 years old, originated from Côte d'Ivoire, who consulted in 2019 to the Medical Teaching Hospital of Cocody, for hemoptysis under a chronical mode.

#### Results:

After examination, the disease of paragonimiasis was diagnosed by positive direct smear. Otherwise, patient was positive to TB after a molecular test

An anti-tuberculosis cure was proposed, and a treatment with praziquantel 600 mg (2 tabs x3 / d for 4 days) allowed us to obtain biological cure without major side effects for paragonimiasis.

#### Conclusion:

The diagnostic issues of paragonimiasis constitute a great challenge for health systems already weakened by the instability due to covid-19 pandemic. The insufficient resources allocated to the health sector showing the lack of integration of the diagnostics of paragonimiasis to pulmonary tuberculosis program are crucial.

The strengthening of human resources, as well as the improvement of the technical platform of reference laboratories in regions, are really needed.

Keywords: Paragonimus, Paragonimiasis, Crabs, Crustacean, Pulmonary tuberculosis, Côte d'Ivoire.

Article History Received: December 4, 2020 Revised: May 16, 2021 Accepted: June 14, 2021

#### 1. INTRODUCTION

Paragonimiasis is an anthropo-zoonosis represents a real health problem in the world. It is estimated 293.8 million people are at risk of paragonimiasis disease and 20.4 million people infected [1, 2].

Humans are infected by consuming fresh or undercooked

crustaceans, which themselves harbor the metacercariae of *Paragonimus* sp. Among dozens of species found in vertebrates, only 8 are present in humans and can cause disease [3].

This disease is rife mainly the Asian continent because of their risk eating habits.

In Africa, nearly twenty countries are affected by pulmonary distomatosis. The majority of cases have been carried out, mainly in Nigeria and Cameroon [4].

<sup>&</sup>lt;sup>1</sup>University Félix Houphouët-Boigny of Abidjan, 01 BP V 166 Abidjan, Cocody, Ivory Coast

<sup>&</sup>lt;sup>2</sup>Université Pelero Gon Coulibaly, BP 1328, Korhogo, Côte d'Ivoire

<sup>&</sup>lt;sup>3</sup>Clinical Research Service, Olopam Pharma and Research and Development, Abidjan 10, Ivory Coast

<sup>&</sup>lt;sup>4</sup>Centre Hospitalier Universitaire de Cocody, BP V13, Abidjan, Ivory Coast

<sup>\*</sup> Address correspondence to this author at University Félix Houphouët-Boigny of Abidjan, 01 BP V 166 Abidjan, Cocody, Ivory Coast; Tel: 00225 21 30 51 18; Fax: 00225 21 30 51 17; E-mail: akadavid2000@yahoo.fr

Cote dIvoire is the third country in terms of frequency. Indeed, the first case was discovered in 1947 from a woman of 36 years-old after lobectomy by Bertrand *et al.* [5]. After this case, Coulibaly *et al.* detected a case of co-infection Schistosomiasis-Paragonimiasis from a child, originated from the west of the country [6].

Subsequently, five cases reported by Assalé in 1977 in the southwest of the country [7]. Then, Bossé worked in this field and reported nine other cases in the same region [8].

Another case was discovered in 1988 in the north of Côte d'Ivoire by Adoubryn *et al.* [9].

Over the past 20 years, most work has been carried out by Aka *et al.* in the south, southwest, and west of the country, respectively in Lauzoua's island, Divo, Lakota, and Abidjan. These studies allowed us to assess the knowledge, attitude, and practice of practioners, as well as the identification of some intermediary hosts of *Paragonimus* [10 - 13].

We report here a case of pulmonary paragonimiasis discovered fortuitously in a patient.

#### 2. CASE REPORT

This case concerned Sir D.B, 26 years old security guard, originated from Côte d'Ivoire, resident in Abidjan. The medical history started 3 months ago. The patient was victim of recurrent cough in January 2019. This cough was described as banal because it was temporary. However, at the beginning of April, the patient presented with the same cough, this time associated with chest and retrosternal burn-like pain triggered

by the effort of coughing. Low abundance hemoptysis, without sign of retention, progressing in a context of night sweats, without fever or weight loss had been reported. There were no dyspnea, asthenia,. Consultation a health center lead to the initiation of antitussive and antibiotic treatment, which not eliminate the symptoms. The patient, therefore, opted for self-medication based on traditional products (plants), which without satisfaction.

The patient report the consumption of shellfish cooked in sauce. A notion of regular alcohol intake is admitted with no precision of the frequency.

While on duty, the patient, on April 14, 2019, with hemoptysis of around 100 cc with dizziness, which led him to seek urgent medical attention at the Teaching Hospital of Cocody.

#### 2.1. On Admission

Vital signs: T = 101.8 ° F, Weight = 70 kg, Height = 1.77 m, Pulse = 62 bpm, Blood pressure: 115/75 mmHg,  $SO_2 = 99\%$  Breathing rate = 17 cycles/mn

Good general condition, colored conjunctiva, clean tongue, no dehydration, no edema of the lower limbs, normal consciousness (Glasgow: 15)

Clinical examination was poor apart from the crackling, basi-thoracic rales found on examination of the pleuro-pulmonary system.

In the course, the patient carried out biological check-ups, as shown in Table 1.

Table 1. Results of biological analyzes and fibroscopic exploration.

Nature of Analysis	Date	Results
Hematology	05/02/2019	• Cytobacteriologic examination of bronchial fluid  - Négative • Hemogram: - Hb: 12,5 g/dl; - WC: 4.4x10³/mm³ - RC: 5.26x10⁶/mm³ - PNN: 79%, PNB: 0%, PNE: 02%, Monocytes:3% Lymphocytes: 16% • Blood Group and Rhesus status: AB Positive • CRP:48 (vr:<6 mg/l)  • Hemogram: - Hb: 13,8 g/dl; - WC: 5.97x10³/mm³ - RC: 5.65x10⁶/mm³ - PNN: 69%, PNB: 0.3%, PNE: 7.9%, Monocytes:6.7% Lymphocytes: 16.2%
04/24/2019 04/22/2019 - 04/15/2019	04/24/2019	
	04/22/2019	
	04/15/2019	
	04/14/2019	• CRP: 192 mg/l • TP: 76% (vr>65%) • TCA:41 sec (vr:32 sec) • TQ:15 sec (vr:13.05 sec)
Parasitology	29/04/2019	• Direct examniation of Sputum - Positive ( <i>Paragonimus</i> sp.)
Bacteriology	04/29/2019	Xpert MTB/RIF     MTB detected, sensible to Rifampicin
-	04/15/2019	Smear microscopy for acid-fast bacilli (AFB)     negative

(Table 1) contd....

Nature of Analysis	Date	Results
Biochemistry	04/16/2019	• Transamiases  -Glutamate-pyruvate transaminase: 22 UI/I (vr:8-49 UI/I)  - Aspartate-Amino-Transférase: 31 UI/I (vr: -48 UI/I)  - Phosphatase alcalin: 68 UI/I (vr: 40-129 UI/I)  - Gamma-Glutamyl-Transpeptidases: 72 UI/I (vr: 7-32 UI/I)
Pneumology	04/26/2019	Bronchic fibroscopy     None suppurative inflamatory bronchial

Haematologically, the patient of the AB Positive blood group. Blood count was normal, an increase in the marker of inflammation was observed. Biochemically, no failure was observed for the kidney functions.

Bronchial fibroscopy revealed non-suppurative left bronchial inflammation. The bronchial suction fluid was analyzed and was unsuccessful.

The patient's sputum was analyzed to visualize numerous *Paragonimus*-eggs with an average of  $74/39 \mu m$  for 17 eggs studied, as shown in Fig. (1).

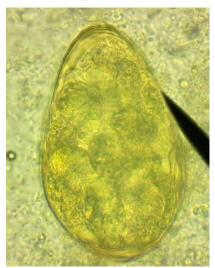

Fig. (1). Egg of Paragonimus sp. (74/37  $\mu m$  ; x400).

Detection of acid-fast *bacilli* in stained and acid-washed smears examined microscopically did not the initial bacteriologic evidence of the presence of *mycobacteria*.

Subsequently, a Gene Xpert/RIF analysis of the bronchoalveolar lavage fluid made it possible to make the diagnosis of pulmonary tuberculosis.

#### 2.3. Treatment

With regard to the treatments, the patient received an antihemorrhagic drug (EXACYL 500 mg x3/day for 4 days), an anti-helmintic drug (Praziquantel 600 mg: 1 tab x3/day for 3 days), and anti-tuberculosis drugs, as prescribed by the national programme.

#### 2.4. Evolution

The course of the disease was marked by a reduction in cough and chest pain frequencies and the disappearance of the hemoptysis two weeks later.

The patient was definitively cured for Paragonimiasis after

a negative control one month later and for TB after 6 months.

#### 3. RESULTS AND DISCUSSION

Pulmonary distomatosis is very common in Asia, unlike Africa, due to culinary habits, which expose them. In Africa, Nigeria is the country most affected by the cause of Nigerian-Biafran War in 1970 which led to such a famine that people were forced to consume undercooked food due to lack of energy source. Cameroon comes in second place because of traditional practices, leading people to consume crab juice, which would have virtues promoting good fertility.

Once ingested, the parasite preferentially migrates to the lungs. However, it can complete its course in any organ and give symptoms and clinical signs related to its location. when it is in the brain, it can lead to epileptic seizures.

Clinically, the majority of symptoms are cough, hemoptysis, dyspnea, chest pain.

Fever is not common symptom, and it can occur as part of a secondary infection. Digestive disorders can be observed and linked to the passage of the worm in the digestive tract.

Biologically, eosinophilia can alert the clinician. There is no particular trouble. The search for *Paragonimus* eggs can be carried out both in the sputum and in the stool since the patient's ingestion of eggs after the cough is possible. In children, it is important to make a gastric tube and look for eggs in the aspirated fluid.

The elevated liver enzymes observed in this study should be related to the alcoholic status of the patient. In paragonimiasis disease, this picture is not frequent.

Serological tests exist but do not make it possible to specify whether it is a new or old infection. Antibodies take a long time to disappear from the circulating blood.

Regarding parasite species, variabilities certainly exist in Africa and are shown in the study by Cabaret *et al.*, which indicates four species in fact [14]. Progress has been made in species' identification in Cameroon and Nigeria. However, in Côte d'Ivoire, the species' questions are not yet elucidated. Complementary work will settle the question definitively.

Therapeutically, the preferential drug for the treatment of Paragonimiasis is Praziquantel with a 2-days regimen a daily dose of  $3 \times 25$  mg/kg orally., the mechanisms of action are not yet fully understood [15]. The side effects of this molecule are well documented and usually tolerated by patients, in particular the metallic taste. However, other alternatives exist, in particular with *Triclabendazole*, *Bitionol*. In the case of paragonimiasis at the complication stage, surgery is sometimes required to root out the adult forms.

#### CONCLUSION

Paragonimiasis is endemic in Côte d'Ivoire. The management of patients suffering from chronic cough characterized by hemoptysis or not should not obscure the differential

diagnosis with paragonimiasis. During the patient's interrogation, the clinician should always keep an open mind and seek crabs' consumption, particularly in endemic areas exposure. Furthermore, the systematic *Paragonimus* eggs detection reflex in the sputum or stools should be planed. The strengthening of human resources, as well as the improvement of the technical platform of reference laboratories in regions in order to identify *Paragonimus* eggs, are urgently needed.

## ETHICS APPROVAL AND CONSENT TO PARTICIPATE

The study was approved by the ethics committee of the Laboratory Search Committee under Code #. 007/RC-04PA 2021.

#### **HUMAN AND ANIMAL RIGHTS**

No animals were used in the study. All the reported experiments involving humans used in the study were in accordance with the ethical standards of the committee responsible for human experimentation and with the Helsinki Declaration of 1975, as revised in 2013.

#### CONSENT FOR PUBLICATION

Informed consent was obtained from the patient involved in this study.

#### STANDARDS OF REPORTING

CARE guidelines and methodology were followed.

#### AVAILABILITY OF DATA AND MATERIALS

The data supporting the conclusions of this study are available from the Laboratory of Parasitology-Mycology, Faculty of Medicine, Abidjan Côte d'Ivoire. The personal and medical data of the patient are not accessible to public. However, data are available from the author [N. A.D.A.] upon reasonable request and with the authorization of the Faculty of Medicine of Abidjan, Côte d'Ivoire.

#### **FUNDING**

None.

#### CONFLICT OF INTEREST

The authors declare no conflict of interest, financial or otherwise.

#### **ACKNOWLEDGEMENTS**

We thank Professor AHUI, J.M. from Teaching Hospital of Cocody, Abidjan, Côte d'ivoire.

#### REFERENCES

- Keiser J, Utzinger J. Emerging foodborne trematodiasis. Emerg Infect Dis 2005; 11(10): 1507-14.
   [http://dx.doi.org/10.3201/eid1110.050614] [PMID: 16318688]
- [2] Richard LK, Eugene JM. Pulmonary infections. In: Richard LK, B. V. Elsevier Science, Eds. Diagnostic Pathology of Infectious Disease. Amsterdam 2010; pp. 125-88.
- [3] Kumar V. Trematode infections and diseases of man and animals. Springer Science & Business Media 1998; p. 356.
- [4] Aka NAD, Adoubryn K, Rondelaud D, Dreyfuss G. Human paragonimiasis in Africa. Ann Afr Med 2008; 7(4): 153-62. [http://dx.doi.org/10.4103/1596-3519.55660] [PMID: 19623916]
- [5] Bertrand J. Pulmonary distomatosis or pulmonary hemoptysis with Paragonimus. Ann Soc Belg Med Trop 1947; 7: 1-4.
- [6] Coulibaly N, Cornet L, Doucet J, Loubière R. Paragonimose pulmonary disease associated with schistosomiasis in Côte -'Lvoire. New Press Med 1975; 4(12): 886. [PMID: 166542]
- [7] Assalé A. Contribution to the study of paragonimiasis in Africa: About the first five cases diagnosed in Côte d'Ivoire MD Thesis. : Strasbourg's University1977.
- [8] Bossse D. Indigenous endemicity and parasitosis in black Africa: About an unusual outbreak of pulmonary distomatosis in Ivory Coast PhD Thesis.: Montpellier's University1984.
- [9] Adou-Bryn K, Ouhon J, Assoumou A, Kassi E, Koné M, Thérizol-Fleury M. Fungi and parasites isolated in 142 liquids bronchial aspiration in Abidjan (Ivory Coast). Med Afr Black 1999; 46: 362-5.
- [10] Aka NA, Assoumou A, Adoubryn KD. A new home of human paragonimiasis discovered in Ivory Coast (Africa west): The case of Lauzoua Island. Med Trop (March) 2009; 69(3): 263-6. [PMID: 19702148]
- [11] Aka NA, Assoumou A, Adoubryn KD. Persistence of an outbreak of paragonimiasis in the department of Lakota, Ivory Coast (Africa from West). Bull Soc Pathol Exot 2008; 101(5): 407-9.
  [PMID: 19192612]
- [12] Aka NA, Assoumou A, Adoubrynk D, Domoua K, Kouadio F. Moyou- Somo, R.; Nakamura-Uchiyama, F.; Nawa, Y.; Rondelaud, D.; Dreyfuss, G. First findings on the seroepidemiology of human paragonimosis at the anti-tuberculosis centre of Divo, Republic of Ivory Coast (West Africa). Parasite 2008; 15(2): 157-61. [http://dx.doi.org/10.1051/parasite/2008152157] [PMID: 18642509]
- [13] Dou GS, Aka NA, Kouadio-Yapo CG. Knowledge of doctors from the abidjan pneumology services on paragonimiasis. Bio-africa review 2018; 17: 9-13.
- [14] Cabaret J, Bayssade-Dufour Ch, Tami G, Albaret JL. Identification of African paragonimidae by multivariate analysis of eggs. Acta Too 1999; 72: 79-89. [http://dx.doi.org/10.1016/S0001-706X(98)00074-6] [PMID: 9924963]
- [15] Chai JY. Praziquantel treatment in trematode and cestode infections: An update. Infect Chemother 2013; 45(1): 32-43. [http://dx.doi.org/10.3947/ic.2013.45.1.32] [PMID: 24265948]

#### © 2021 David AKA et al.

This is an open access article distributed under the terms of the Creative Commons Attribution 4.0 International Public License (CC-BY 4.0), a copy of which is available at: https://creativecommons.org/licenses/by/4.0/legalcode. This license permits unrestricted use, distribution, and reproduction in any medium, provided the original author and source are credited.